

# **Airway Volume Analysis**

CephX ID: 592990 Age: 15 Practitioner:

First name: Airway Volume Analysis Gender: Male Cephx Last name: Sample

Date of analysis: 08-Jan-2024 ΑI

Total airway volume	Minimal area slice
7.102 cc	50.13 mm
Minimal AP diameter	Minimal RL diameter
4.50 mm	13.50 mm

## **Sagital View**

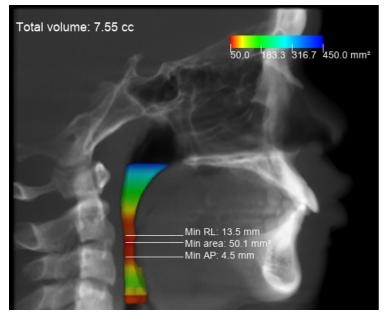

#### **Coronal View**

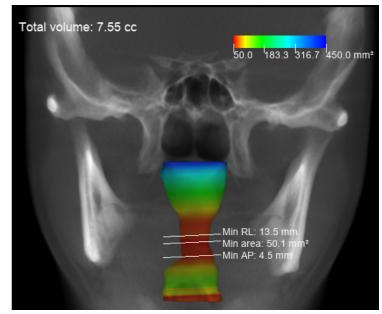

#### **Minimal Area Slice**



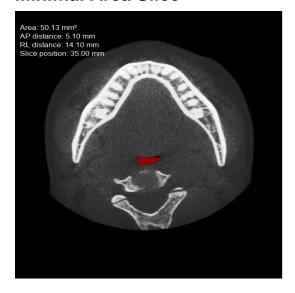

#### **Minimal AP Slice**



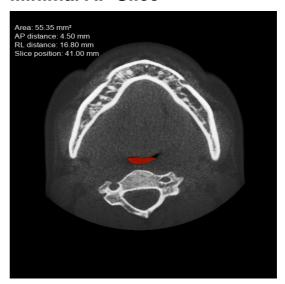

#### **Bottom Slice**



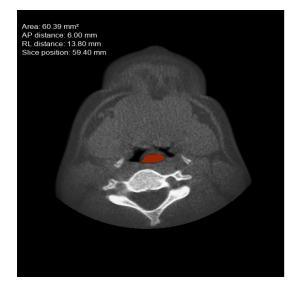

# **Top Slice**



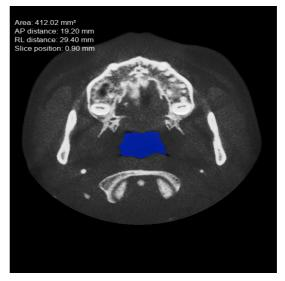

### **Minimal Right-Left Slice**

